Coarctation of the Aorta (continued)

4. Synthetic patch angioplasty



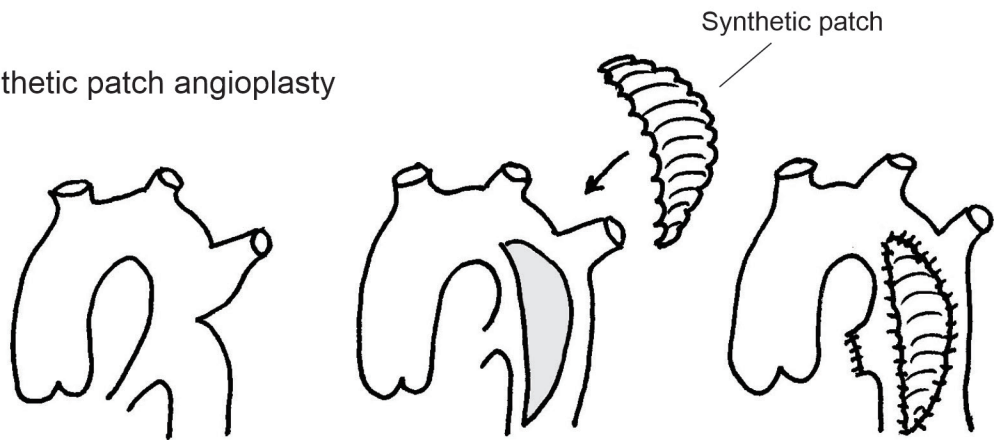

5. Reverse subclavian flap angioplasty with extended end-to-end

